

# Transesophageal Echocardiography of Mitral Valve Repair in a Case of Sinus of Valsalva Aneurysm: 2D versus 3D

Devishree Das<sup>1</sup> Neeti Makhija<sup>1</sup> Tarun Patra<sup>1</sup>

<sup>1</sup> Department of Cardiac Anaesthesia and Critical Care, Cardiothoracic Centre, Cardiothoracic and Neurosciences Centre, All India Institute of Medical Sciences, New Delhi, India

J Card Crit Care 2022;6:84-88.

### Abstract

## Keywords

- 2D echocardiography
- ► 3D echocardiography
- Alfieri stitch
- mitral valve repairsinus of Valsalva
- repair
- transesophageal echocardiography

Mitral valve repair is a common and preferred technique over mitral valve replacement whenever it is feasible. Transesophageal echocardiography (TEE) not only reliably identify repairable mitral valve but also guide appropriate intervention. In addition to two-dimensional (2D) TEE, the three-dimensional (3D) technique clearly delineates size and shape of mitral valve apparatus, and determine the repairability and success of repair technique. We illustrate the 2D and 3D TEE techniques that guided the surgical intervention for Alfieri repair.

(e-mail: neetimakhija@hotmail.com).

Mitral valve repair is a common and preferred technique over mitral valve replacement whenever it is feasible. Transesophageal echocardiography (TEE) not only reliably identify repairable mitral valve but also guide appropriate intervention. In addition to two-dimensional (2D) TEE, the threedimensional (3D) technique clearly delineates size and shape of mitral valve apparatus, determine repairability and success of repair technique. We illustrate the 2D and 3D TEE techniques that guided the surgical intervention for Alfieri repair.

A 49-year-old hypertensive woman was admitted to the hospital with shortness of breath for 3 months. She had sudden onset of breathlessness and chest pain radiating to the back, which relieved on taking rest. She had raised urea and creatinine level, for which nephrology consultation was done.

Transthoracic echocardiography revealed non-coaptation of aortic valve, sinus of Valsalva (SOV) aneurysm with right coronary cusp prolapsed, severe aortic regurgitation with holodiastolic flow reversal in descending thoracic aorta (DTA), enlarged left ventricle, moderate mitral regurgitation. Contrast-enhanced computed tomography revealed mild cardiomegaly with suspected mild focal dilatation of the right coronary cusp of aortic sinus. Medical management with diuretics and vasodilators was instituted. She had raised urea and creatinine level, therefore, nephrology opinion, and optimization was done prior to planning for aortic valve replacement (AVR) with SOV aneurysm repair.

Address for correspondence Neeti Makhija, MD, Room No. 9, 7th

Cardiothoracic Centre, All India Institute of Medical Sciences, New

Floor, Department of Cardiac Anaesthesia and Critical Care,

Delhi, Ansari Nagar, New Delhi 110029, India

The patient was taken to operation theater for surgical intervention. All ASA monitors attached, large bore venous access, and left radial arterial line were secured. Balanced anesthesia technique was used for induction with injection fentanyl, midazolam, etomidate, and intubation facilitated with muscle relaxant rocuronium. Patient's hemodynamics was well maintained during intraoperative period. A triplelumen central venous catheter was inserted in the right internal jugular vein and TEE probe was placed.

DOI https://doi.org/ 10.1055/s-0042-1750173. ISSN 2457-0206. © 2022. Official Publication of The Simulation Society (TSS), accredited by International Society of Cardiovascular Ultrasound (ISCU). All rights reserved.

This is an open access article published by Thieme under the terms of the Creative Commons Attribution-NonDerivative-NonCommercial-License, permitting copying and reproduction so long as the original work is given appropriate credit. Contents may not be used for commercial purposes, or adapted, remixed, transformed or built upon. (https://creativecommons.org/licenses/by-nc-nd/4.0/)

Thieme Medical and Scientific Publishers Pvt. Ltd., A-12, 2nd Floor, Sector 2, Noida-201301 UP, India

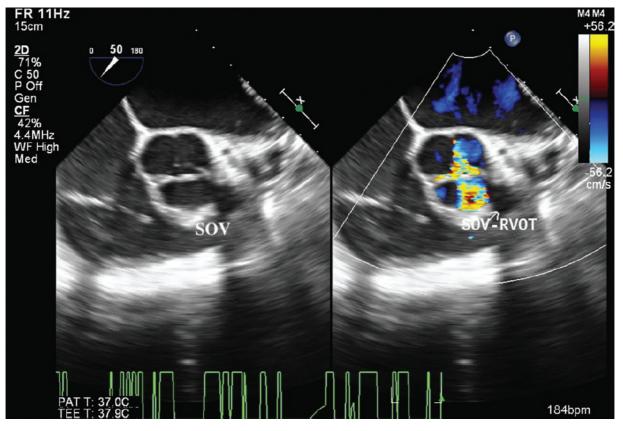

**Fig. 1** Mid-esophageal aortic valve (AoV) short axis view with color comparison showing tricuspid AoV and aneurysmal dilatation of the right coronary sinus of Valsalva (SOV).

TEE was performed using an X7-2t Philips's ultrasound probe and machine (iE33 model; Philips, Bothell, WA, USA). TEE revealed dilated right SOV in the mid esophageal aortic valve short axis view (Fig. 1) and in the mid-esophageal long axis view (Fig. 2) (Video 1). On color Doppler interrogation, moderate-to-severe aortic regurgitation (**-Video 2**) was noted having vena contracta 0.52 cm (Fig. 3A), pressure half time 274 ms (Fig. 3B), jet width to LVOT width around 0.6 (>Fig. 3C), and holodiastolic flow reversal in the DTA ( > Fig. 3D). Moderate mitral regurgitation with central jet having vena contracta 0.42 cm (Fig. 4A) was found. Repairability criteria was met, with anterior mitral leaflet length 2.54 cm, (Fig. 4B) C-sept distance 3.9 cm, coaptation distance 1.5 cm, and coaptation area 2.94 cm<sup>2</sup> (**Fig. 4C**), and posterior mitral leaflet length 1.3 cm (**-Fig. 4D**). Cardiopulmonary bypass (CPB) was instituted after adequate heparinization. Sinus of Valsalva aneurysm was repaired with trans aortic Gortex patch and aortic valve replacement done with a #21 mm St Jude valve. Aortic cross clamp was released after 76 minutes. With the support of dobutamine 5 µg/kg/min, and nitroglycerin 0.5 µg/kg/min CPB was weaned. Post CPB, TEE done, which revealed increased severity of mitral regurgitation with vena contracta of 0.52 cm (**Fig. 5**). Therefore, it was planned to go on CPB again for mitral valve repair. Mitral valve repair was performed by Alfieri technique. After 22 minutes, aortic cross

clamp was released. TEE was done again, which revealed adequate size double orifice mitral valve (**- Fig. 6**) (**- Video 3**). After protamine neutralization and adequate hemostasis patient shifted to the ICU after the surgery for further postoperative management. After 6 hours of mechanical ventilation, the patient was extubated and the patient was discharged after 5 days.

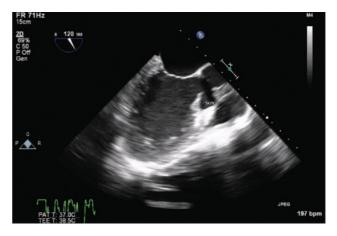

**Fig. 2** Mid-esophageal long axis view illustrating asymmetric dilatation of the right coronary sinus of Valsalva (SOV).

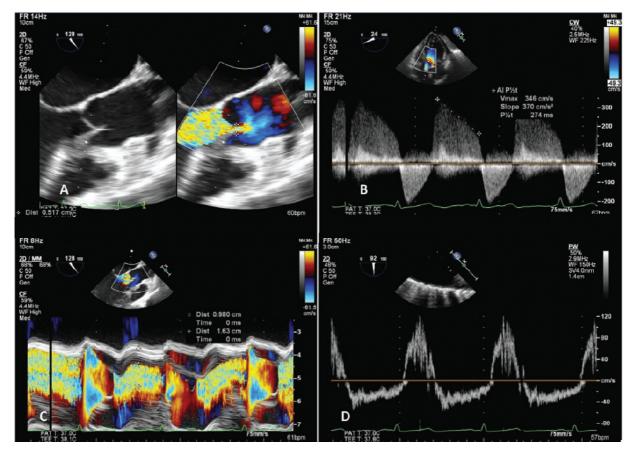

**Fig. 3** Demonstration of severe aortic regurgitation: Mid-esophageal aortic valve (AoV) long axis view with color comparison showing vena contracta 0.52 cm (A), Continuous wave Doppler interrogation across aortic valve in the deep transgastric view, revealing a pressure half time of 274 ms (B), colored M- mode in the mid-esophageal aortic valve (AoV) long axis view measuring jet width to LVOT width ratio of around 0.6 (C), and holodiastolic flow reversal noted on pulse wave Doppler interrogation in the descending thoracic aorta (D).

### Video 1

Mid oesophageal long axis view illustrating asymmetric dilatation of right coronary sinus of Valsalva (SOV). Online content including video sequences viewable at: https://www.thieme-connect.com/products/ ejournals/html/10.1055/s-0042-1750173.

#### Video 2

Mid oesophageal Aortic valve (AoV) Long axis view with color comparison showing severe aortic regurgitation. Online content including video sequences viewable at: https://www.thieme-connect.com/products/ejournals/ html/10.1055/s-0042-1750173.

#### Video 3

3-Dimensional mitral enface view (zoomed) illustrating double orifice mitral valve after edge-to-edge MV repair i.e., Alfieri stitch. Online content including video sequences viewable at: https://www.thiemeconnect.com/products/ejournals/html/10.1055/s-0042-1750173.

The edge-to-edge MV repair (i.e., Alfieri stitch) can pose a unique challenge in assessing iatrogenic mitral stenosis (MS). The Alfieri stitch was introduced in the 1990s to repair mitral valve (MV) with complex pathology.<sup>1</sup> This technique relies on the precise identification of the regurgitant jet and area of leaflet coaptation and requires suture placement to approximate the free edges at the specific site of malcoaptation, resulting in a doubleorifice MV inflow. The two created orifices may have relatively the same or different sizes depending on the site of suture placement

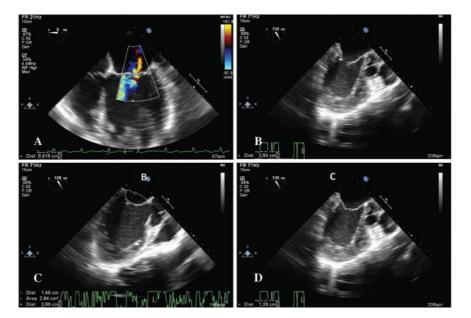

**Fig. 4** Demonstration of moderate mitral regurgitation: mid-esophageal four-chamber view with color Doppler interrogation showing a central regurgitant jet having vena contracta 0.42 cm (A). Mid-esophageal long axis view illustrating the anterior mitral leaflet length 2.54 cm, (B) C-sept distance 3.9 cm, tenting height 1.5 cm and tenting area 2.94 cm,<sup>2</sup> (C) and posterior mitral leaflet length of 1.3 cm (D).

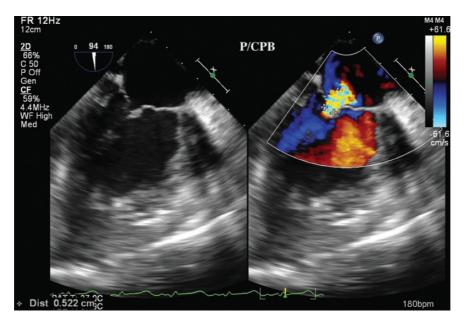

**Fig. 5** Post cardiopulmonary bypass (P/CPB) mid-esophageal four-chamber view with color Doppler interrogation demonstrating a central regurgitant jet having vena contracta 0.52 cm.

along the leaflet coaptation line.<sup>2,3</sup> Intraoperatively, TEE plays a vital role in guiding the surgical technique and determine the success of repair technique.<sup>4</sup> The use of two-dimensional and the three-dimensional TEE technique clearly delineate size and shape of double-orifice MV inflow and the adequacy of flow across it.<sup>5</sup>

Conflict of Interest None declared.

#### References

- 1 Alfieri O, Maisano F, De Bonis M, et al. The double-orifice technique in mitral valve repair: a simple solution for complex problems. J Thorac Cardiovasc Surg 2001;122(04):674–681
- 2 Pereda D, Topilsky Y, Nishimura RA, Park SJ. Asymmetric Alfieri's stitch to correct systolic anterior motion after mitral valve repair. Eur J Cardiothorac Surg 2011;39(05):779–781
- 3 Myers PO, Khalpey Z, Maloney AM, Brinster DR, D'Ambra MN, Cohn LH. Edge-to-edge repair for prevention and treatment of

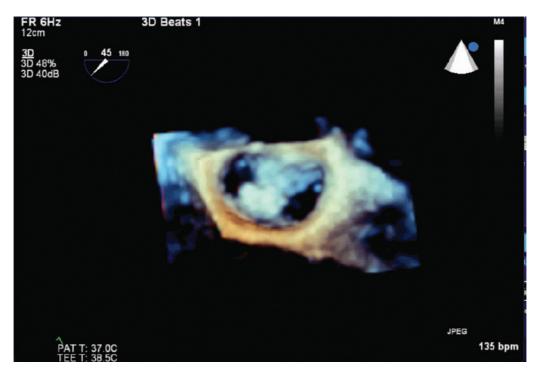

Fig. 6 Three-dimensional mitral enface view (zoomed) illustrating double-orifice mitral valve after edge-to-edge MV repair, i.e., Alfieri stitch.

mitral valve systolic anterior motion. J Thorac Cardiovasc Surg 2013;146(04):836-840

- 4 Bader SO, Lattouf OM, Sniecinski RM. Transesophageal echocardiography of the edge-to-edge technique of mitral valve repair. Anesth Analg 2007;105(05):1231–1232
- <sup>5</sup> Maisano F, Redaelli A, Pennati G, Fumero R, Torracca L, Alfieri O. The hemodynamic effects of double-orifice valve repair for mitral regurgitation: a 3D computational model. Eur J Cardiothorac Surg 1999;15(04):419–425