



# Journal of Cardiac Critical Care TSS

Surgical Technique Cardiac Critical Care

# INTERNATION OF CALL CARE IN THE OWNER OF CALL CARE INTE OWNER OF CALL CARE INTO OWNER OWNE

# Technical Details of Anatomic Restoration of an Isolated Anomalous Origin of the Right Pulmonary Artery from the Ascending Aorta into the Pulmonary Trunk: A Video Presentation

Ujjwal K. Chowdhury<sup>1</sup>, Niwin George<sup>2</sup>

<sup>1</sup>Department of Cardiothoracic and Vascular Surgery, National Institute of Medical Sciences and Research, Jaipur, Rajasthan, <sup>2</sup>Department of Cardiothoracic Vascular and thoracic Surgery, Cardiothoracic and Neurosciences Centre, All India Institute of Medical Sciences, New Delhi, India.

### \*Corresponding author:

Ujjwal K. Chowdhury, Department of Cardiothoracic and Vascular Surgery, National Institute of Medical Sciences and Research, Jaipur, Rajasthan, India.

ujjwalchow@rediffmail.com

Received: 31 August 2024 Accepted: 09 September 2024 Published: 24 October 2024

**DOI** 10.25259/JCCC\_42\_2024

Video available online at https://dx.doi.org/10.25259/ JCCC\_42\_2024

Quick Response Code:



# ABSTRACT

We present here-in a 3-month-old male child with anomalous origin of the right pulmonary artery from the ascending aorta with a left-sided persistent arterial duct who underwent division of the anomalous right pulmonary artery, re-implantation of the same in the pulmonary trunk with concomitant ligation of the arterial duct Post-operative recovery was uneventful.

Keywords: Anomalous origin of the right pulmonary artery from the ascending aorta, Hemitruncus, Aortopulmonary septal defect

# INTRODUCTION

Described first in 1868, the anomalous origin of a pulmonary artery from the ascending aorta commands substantial interest due to the rarity of this conotruncal malformation and expectation of a nearly normal life expectancy for survivors of repair in infancy.<sup>[1-6]</sup> The malformation, also known as hemitruncus and aortopulmonary septal defect type III, accounts for 0.12% of all congenital heart diseases.<sup>[7]</sup> Nearly, all cases involve the right pulmonary artery.<sup>[5,8]</sup>

It occurs as an isolated lesion in 20% of cases.<sup>[1-6,9]</sup> The most common co-existing lesion is persistent arterial duct, present in about 50% of cases.<sup>[5]</sup> Origin of the left pulmonary artery from the ascending aorta is rare. The anomalous origin of the left pulmonary artery occurs as an isolated lesion in about 40% of cases, usually co-existing with right aortic arch.<sup>[7,10-14]</sup> Other less common associated cardiac anomalies include ventricular septal defect, aortopulmonary window, coarctation of aorta, interrupted aortic arch, tetralogy of Fallot, and atrial septal defect.<sup>[8,15-20]</sup> Severe contralateral left pulmonary vein stenosis may co-exist.<sup>[8,15-20]</sup>

This is an open-access article distributed under the terms of the Creative Commons Attribution-Non Commercial-Share Alike 4.0 License, which allows others to remix, transform, and build upon the work non-commercially, as long as the author is credited and the new creations are licensed under the identical terms. ©2024 Published by Scientific Scholar on behalf of Journal of Cardiac Critical Care TSS

The right pulmonary artery origin is rarely stenosed and vessel is usually as large or larger than the normally connected left pulmonary artery.<sup>[21,22]</sup> Despite differences in the origin of the pulmonary arteries, pulmonary hypertension in both the normally connected and anomalously connected pulmonary arteries are uniformly present.<sup>[10,11,23-26]</sup>

Anomalous origin of the right pulmonary artery from the ascending aorta in the presence of separate aortic and pulmonary valves without interposition of ductal tissue is the result of severe unequal partitioning of the aortopulmonary trunk by conotruncal ridges.<sup>[9]</sup> Till 2010, 171 cases of anomalous origin of the right pulmonary artery and 77 cases of anomalous origin of the left pulmonary artery have been reported.<sup>[6,27,28]</sup>

Diagnosis of this disease entity in infancy is an indication of an urgent operation. The operation is contraindicated in late presenters with excessive elevation of pulmonary vascular resistance in the normally connected lung.<sup>[5]</sup> The difficulty lies in assessing resistance in the anomalously connected lung before surgery. A nuclear lung perfusion scan in combination with data from cardiac catheterization may be helpful to calculate independent pulmonary vascular resistance in each lung.

About 70% of untreated patients are dead by 6 months of age and 80% by 1 year of age. Intractable cardiac failure is the usual cause of death.<sup>[3,29-38]</sup> Survivors of repair in infancy have normal pulmonary artery pressure late postoperatively and presumably a normal life expectancy.<sup>[3,4]</sup> Literature documents two isolated reports of satisfactory reduction of the right and left pulmonary artery pressure after surgery, operated at an age of 20 years and 23 years, respectively.<sup>[37,38]</sup>

# SURGICAL TECHNIQUES

### Position and surgical approach

Following median sternotomy, the thymus was subtotally excised taking care not to expose the brachiocephalic vein. The pericardium was incised to the right of the midline with scissors and not cautery to avoid inadvertent cauteryinduced ventricular fibrillation. Note the tense distended right pulmonary artery arising anomalously from the left posterolateral side of the mid-ascending aorta [Video 1].

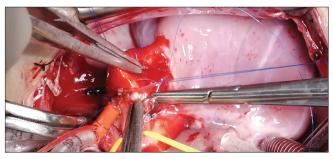

Video 1: Position and surgical approach of the right hemitruncus.

# Aortic and venous cannulation, dissection of the ascending aorta, and main pulmonary trunk

The operation was performed with mild hypothermic cardiopulmonary bypass at 32°C. Angled venous cannulas were inserted into the superior and inferior caval veins and distal ascending aortic cannulation. The ascending aorta and main pulmonary trunk were separated from each other as much as feasible without compromising hemodynamics.

### Ligation of the persistent arterial duct

The persistent arterial duct was dissected on the superior surface of the pulmonary artery and ligated in continuity using No. 2 ductus silk.

# Mobilization of the right pulmonary artery and isolation of the aorta and right pulmonary artery

The ascending aorta and pulmonary trunk were dissected using low voltage cautery (15–20 MV) avoiding injury during dissection. The right pulmonary artery was subsequently mobilized along its entire intrapericardial course. The aorta and right pulmonary artery were looped using elastomer vessel loops.

# Cross clamping of the aorta and right pulmonary artery; administration of antigrade root cardioplegia

The aorta and right pulmonary artery were individually crossclamped and antegrade St. Thomas-based (1:4) cold blood cardioplegia was administered into the aortic root. Topical cooling was additionally used for myocardial preservation.

### Venting of the cardiac chambers

A small right atriotomy was done after snugging the inferior caval vein for decompression of the right heart chambers. The left heart was vented through a small atrioseptostomy and insertion of a No.13 DLP suction vent (Medtronic Inc., Medtronic Parkway N.E., Minneapolis, MN, USA).

# Transection of the right pulmonary artery at its origin from the ascending aorta

The right pulmonary artery was transected at its aortic origin 5-6 mm away from its origin to facilitate later repair without causing aortic narrowing and distortion.

# Repair of the aortic window and mobilization of the proximal end of the right pulmonary artery

The aortic opening was subsequently sutured in two layers, using 6-0 polypropylene suture (Johnson and Johnson Ltd., Ethicon,

LLC, San Lorenzo, USA), avoiding iatrogenic narrowing and distortion. The proximal one-third of the right pulmonary artery was mobilized to facilitate tension-free suturing.

# Creation of a new window on the side of the main pulmonary trunk

The right lateral border of the proximal pulmonary trunk was opened in between stay sutures at an appropriate location, creating a similar-sized opening as that of the transected right pulmonary artery.

# Reimplantation of the transected right pulmonary artery into the neopulmonary trunk

The transected end of the right pulmonary artery was spatulated and matched to the opening of the pulmonary trunk to prevent anastomotic narrowing. Subsequently, the transected end of the right pulmonary artery was anastomosed to the opening of the neopulmonary trunk using 6-0 polypropylene suture.

# Deairing of the cardiac chambers and removal of the left atrial vent

After removing the left atrial vent, the left atrium was passively filled with saline for deairing and the atrioseptostomy was suture closed after resuming ventilation.

# Closure of the right atriotomy

The right atriotomy was closed in two layers using 5-0 polypropylene suture.

The child was subsequently weaned off cardiopulmonary bypass. After decannulating the cardiac chambers, the chest was subsequently closed in layers.

### Short-and long-term results

The child was ventilated overnight and extubated after 12 hours (h). The child required perioperative dobutamine 5 mcg/kg/min and nitro-glycerine 0.5 mcg/kg/min for 72 h. Subsequently, the inotropes were weaned off and discharged home on the 12<sup>th</sup> postoperative day. Postoperatively, at a median follow-up of 98 months, the child is asymptomatic, on nil medications and not in cardiac failure, with Ross clinical score of 2. Echocardiographically, the child has normal biventricular function without any residual anastomotic gradient.

# CONCLUSION

We conclude that division and direct re-implantation of the anomalous right pulmonary artery into the pulmonary trunk is safe, expedient and obviates the need for prosthetic materials. In addition, direct anastomosis maintains viability, grows with age, and helps to avoid thrombosis.

### Ethical approval

The Institutional Review Board approval is not required.

### Declaration of patient consent

The author certifies that they have obtained all appropriate patient consent.

### Financial support and sponsorship

Nil.

### **Conflicts of interest**

There are no conflicts of interest.

# Use of artificial intelligence (AI)-assisted technology for manuscript preparation

The authors confirm that there was no use of artificial intelligence (AI)-assisted technology for assisting in the writing or editing of the manuscript and no images were manipulated using AI.

# REFERENCES

- Fraentzel O. Ein Fall Von Abnormer Communication Der Aorta Mit Der Arteria Pulmonalis. Virchows Arch 1868; 43:420.
- 2. Binet JP, Ribierre M, Dagonnet Y, Le Loch H, Loth P, Planche C, *et al.* Right Pulmonary Artery Originating from Ascending Aorta. Reimplantation in an Infant Of 4 kg. Arch Mal Coeur Vaiss 1975;68:415.
- 3. Kajihara N, Imoto Y, Sakamoto M, Ochiai Y, Kan-o M, Joo K, *et al.* Surgical Results of Anomalous Origin of the Right Pulmonary Artery from the Ascending Aorta Including Reoperation for Infrequent Complications. Ann Thorac Surg 2008;85:1407-11.
- 4. Keane JF, Maltz D, Bernhard WF, Corwin RD, Nadas AS. Anomalous Origin of One Pulmonary Artery from the Ascending Aorta. Diagnostic, Physiological and Surgical Considerations. Circulation 1974;50:588-94.
- Penkoske PA, Castañeda AR, Fyler DC, Van Praagh R. Origin of Pulmonary Artery Branch from Ascending Aorta. Primary Surgical Repair in Infancy. J Thorac Cardiovasc Surg 1983;85:537-45.
- Peng EW, Shanmugam G, Macarthur KJ, Pollock JC. Ascending Aortic Origin of a Branch Pulmonary Artery-Surgical Management and Long-term Outcome. Eur J Cardiothorac Surg 2004;26:762-6.
- 7. Cheng W, Xiao Y, Zhong Q, Wen R. Anomalous Origin of

Left Pulmonary Artery Branch from the Aorta with Fallot's Tetralogy. Thorac Cardiovasc Surg 2008;56:432-4.

- 8. Calder AL, Brandt PW, Barratt-Boyes BG, Neutze JM. Variant of Tetralogy of Fallot with Absent Pulmonary Valve Leaflets and Origin of One Pulmonary Artery from the Ascending Aorta. Am J Cardiol 1980;46:106-16.
- Richardson JV, Doty DB, Rossi NP, Ehrenhaft JL. The Spectrum of Anomalies of Aortopulmonary Septation. J Thorac Cardiovasc Surg 1979;78:21-7.
- Caudill DR, Helmsworth JA, Daoud G, Kaplan S. Anomalous Origin of Left Pulmonary Artery from Ascending Aorta. J Thorac Cardiovasc Surg 1969;57:493-506.
- 11. Herbert WH, Rohman M, Farnsworth P, Swamy S. Anomalous Origin of Left Pulmonary Artery from Ascending Aorta, Right Aortic Arch and Right Patent Ductus Arteriosus. Chest 1973;63:459-61.
- 12. Kutsche LM, Van Mierop LH. Anomalous Origin of a Pulmonary Artery from the Ascending Aorta: Associated Anomalies and Pathogenesis. Am J Cardiol 1988;61:850-6.
- Robin E, Silberberg B, Ganguly SN, Magnisalis K. Aortic Orgin of the Left Pulmonary Artery. Variant of Tetralogy of Fallot. Am J Cardiol 1975;35:324-9.
- 14. Schiller M, Williams TE Jr., Craenen J, Hosier DM, Sirak HD. Anomalous Origin of Left Pulmonary Artery from the Ascending Aorta. Vasc Surg 1971;5:126-32.
- 15. Carrel T, Pfammatter JP. Interrupted Aortic Arch, Aortopulmonary Window and Aortic Origin of the Right Pulmonary Artery: Single Stage Repair in a Neonate. Eur J Cardiothorac Surg 1997;12:668-70.
- Czarnecki SW, Hopeman AR, CHild PL. Tetralogy of Fallot with Aortic Origin of the Left Pulmonary Artery: Radiographic and Angiocardiographic Considerations. Report of a Case. Dis Chest 1964;46:97-101.
- 17. Findlay CW Jr., Maier HC. Anomalies of the Pulmonary Vessels and Their Surgical Significance, with a Review of Literature. Surgery 1951;29:604-41.
- Gula G, Chew C, Radley-Smith R, Yacoub M. Anomalous Origin of the Right Pulmonary Artery from the Ascending Aorta Associated with Aortopulmonary Window. Thorax 1978;33:265-9.
- 19. Kuers PF, McGoon DC. Tetralogy of Fallot with Aortic Origin of the Right Pulmonary Artery. Surgical Implications. J Thorac Cardiovasc Surg 1973;65:327-31.
- 20. Morgan J, Pitman R, Goodwin JF, Steiner RE, Hollman A. Anomalies of the Aorta and Pulmonary Arteries Complicating Ventricular Septal Defect. Br Heart J 1962;24:279-92.
- 21. Morgan JR. Left Pulmonary Artery from Ascending Aorta in Tetralogy of Fallot. Circulation 1972;45:653-7.
- 22. Kauffman SL, Yao AC, Webber CB, Lynfield J. Origin of the Right Pulmonary Artery from the Aorta. A Clinicalpathologic Study of Two Types Based on Caliber of the Pulmonary Artery. Am J Cardiol 1967;19:741-8.
- 23. Mudd JG, Willman VL, Riberi A. Origin of One Pulmonary Artery from the Aorta. Am Rev Respir Dis 1964;89:255-63.

- 24. Porter DD, Canent RV Jr., Spach MS, Baylin GJ. Origin of the Right Pulmonary Artery from the Ascending Aorta. Unusual Cineangio Cardiographic and Pathologic Findings. Circulation 1963;27:589-93.
- 25. Rosenberg HS, Hallman GL, Wolfe RR, Latson JR. Origin of the Right Pulmonary Artery from the Aorta. Am Heart J 1966;72:106-15.
- 26. Pool PE, Averill KH, Vogel JH. Effect of Ligation of Left Pulmonary Artery at Birth on Maturation of Pulmonary Vascular Bed. Med Thorac 1962;19:362-9.
- 27. Prifti E, Bonacchi M, Murzi B, Crucean A, Bernabei M, Luisi VS, *et al.* Anomalous Origin of the Left Pulmonary Artery from the Aorta. Our Experience and Literature Review. Heart Vessels 2003;18:79-84.
- 28. Nathan M, Rimmer D, Piercey G, del Nido PJ, Mayer JE, Bacha EA, *et al.* Early Repair of Hemitruncus: Excellent Early and Late Outcomes. J Thorac Cardiovasc Surg 2007;133:1329-35.
- 29. Bopp VF. Anormale Arterielle Gefassversorgung der Rechten Lunge. Zentralbl Allg Pathol 1949;85:155.
- Calazel P, Martinez J. Abnormal Origin of 1 of 2 Pulmonary Arteries from the Ascending Aorta. Arch Mal Coeur Vaiss 1975;68:397.
- Doering H. Angeborener Defekt der Rechten Lungenarterie. Stud Pathol Entwick 1914;2:41.
- Kadoma K, Sugiura S, Saito M, Takao T. Anomalous Origin of Right Pulmonary Artery from Ascending Aorta. Heart 1971;3:786.
- 33. Vasquez-Perez J, Pereda-Perez RA, Frontera-Izquierdo P. Aortic Origin of the Right Pulmonary Artery. Review and Report of Two Cases. Am Esp Pediatr 1976;9:584.
- 34. Vasquez SF, Trevino CP, Angulo O. Origin of the Right Pulmonary Artery from the Aorta and Right Endocardial Fibroelastosis. Report of a Case and Review of the Literature. Arch Dis Cardiol Mex 1966;36:184.
- Weintraub RA, Fabian CE, Adams DF. Ectopic Origin of One Pulmonary Artery from Ascending Aorta. Radiology 1966;86:666.
- Benatar A, Kinsley RH, Milner S, Dansky R, Hummel DA, Levin SE. Surgical Correction for One Pulmonary Artery Arising from Ascending Aorta-report of Five Cases. Int J Cardiol 1987;16:249.
- 37. Juca ER. Origin of Right Pulmonary Artery from Ascending Aorta (Letter). J Thorac Cardiovasc Surg 1984;88:458.
- Long MA, Brown SC, de Vries WJ. Anomalous Origin of the Right Pulmonary Artery from the Ascending Aorta: A Surgical Case Study in an Adult Patient with "Irreversible" Pulmonary Vascular Disease. J Card Surg 2009;24:212-5.

How to cite this article: Chowdhury UK, George N. Technical Details of Anatomic Restoration of an Isolated Anomalous Origin of the Right Pulmonary Artery from the Ascending Aorta into the Pulmonary Trunk: A Video Presentation. J Card Crit Care TSS. 2024;8:242-5. doi: 10.25259/JCCC\_42\_2024