



Case Series Cardiac Critical Care

Journal of Cardiac Critical Care TSS



Coronary Revascularization following Failed Multiple Percutaneous Coronary Intravascular Stents

V. Bharath¹, Milind Hote¹

¹Department of Cardiothoracic and Vascular Surgery, All India Institute of Medical Sciences, New Delhi, India.

*Corresponding author:

V. Bharath,

Department of Cardiothoracic and Vascular Surgery, All India Institute of Medical Sciences, New Delhi, India.

drbharathv@gmail.com

Received: 20 July 2024 Accepted: 04 September 2024 Published: 24 October 2024

DOI 10.25259/JCCC_35_2024

Quick Response Code:



ABSTRACT

Multiple blocked percutaneous coronary intervention (PCI) stents pose a significant challenge while planning coronary artery bypass grafting (CABG). In most cases, a suitable target site for distal graft anastomosis is difficult to obtain. In this technically challenging case report, we discuss a case of a 40-year-old male presenting with recurrent angina due to blocked multiple PCI stents in the left anterior descending (LAD) vessel. He underwent CABG in which, due to the non-availability of a suitable target site in LAD, the previous stents in LAD had to be excised along with intima and bypass grafting performed by implanting long segment vein patch over the endarterectomized LAD and left internal mammary artery anastomosed over the vein patch. The post-operative course was uneventful. The patient was extubated on post-operative day (POD) 1 and shifted out of the intensive care unit on POD3. He was discharged in stable condition on POD5. In cases where CABG needs to be performed following multiple failed PCI stents, the option of stent excision along with CABG is a safe option with good short-term results.

Keywords: Blocked stents, Coronary artery bypass grafting, Revascularization, Endarterectomy

INTRODUCTION

Multiple blocked Percutaneous Coronary Intervention (PCI) stents pose a significant challenge while planning Coronary Artery Bypass Grafting (CABG). In most cases, a suitable target site for distal graft anastomosis is difficult to obtain.

CASE REPORT

In this technically challenging case report, we discuss a case of 40-year aged Indian male nonhypertensive, non-diabetic with a smoking history of 10 years. He presented to us with recurrent chest pain for 6 months. He had previously undergone percutaneous coronary intervention (PCI) with multiple stent placements (drug eluting stents) in the left anterior descending (LAD) artery twice, around 6 months and 1 year ago. On evaluation, coronary angiography showed all stents blocked in the LAD vessel due to in-stent restenosis (ISR). Hence, after obtaining informed consent, he was taken up for coronary artery bypass grafting (CABG) surgery.

During the procedure, there was no suitable target site in LAD for grafting. Stents were densely adherent to LAD intima. Hence, it had to be excised along with LAD intima [Figure 1]. Bypass grafting was performed by implanting a long segment vein patch over the endarterectomized

This is an open-access article distributed under the terms of the Creative Commons Attribution-Non Commercial-Share Alike 4.0 License, which allows others to remix, transform, and build upon the work non-commercially, as long as the author is credited and the new creations are licensed under the identical terms. ©2024 Published by Scientific Scholar on behalf of Journal of Cardiac Critical Care TSS

LAD [Figure 2], and the left internal mammary artery was anastomosed over the vein patch.

Post-operative course was uneventful. The patient was extubated on post-operative day (POD) 1 and shifted out of the intensive care unit on POD3. He was discharged in stable condition on POD 5 with low-dose warfarin therapy along with routine post-CABG medications.

DISCUSSION

Multiple failed PCI stents due to ISR pose a significant challenge during surgical coronary revascularization.^[1] Repeat PCI is not feasible due to previously performed PCI procedures. In such cases, before CABG is contemplated, various techniques like scoring balloon angioplasty can be performed. Furthermore, ablative procedures like excimer laser coronary atherectomy or rotational atherectomy with intravascular lithotripsy can also be considered. Long-term results are also not good with repeat PCI in cases with ISR in multiple stents. Surgical revascularization with CABG remains the ideal choice in such cases.^[2] Few case reports

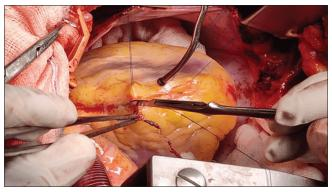

Figure 1: Stent being removed from the left anterior descending along with vessel intima.

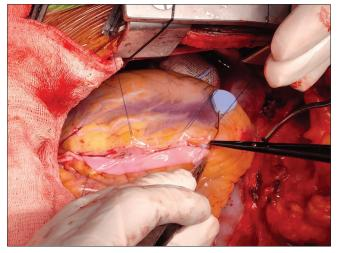

Figure 2: Vein patch being sutured over left anterior descending.

have demonstrated good results with CABG in such case scenarios.^[3,4] During CABG, the majority of the patients would require endarterectomy due to the densely adhered stents on vessel intima.^[5-9] Endarterectomy needs to be performed with utmost care as the posterior wall of coronary artery may be injured in endarterectomy cases.^[5]

CONCLUSION

In cases where CABG needs to be performed following multiple failed PCI stents, the option of stent excision along with CABG is a safe option with good short-term results. Further studies are required for ascertain long-term outcomes.

Ethical approval

The Institutional Review Board approval is not required.

Declaration of patient consent

The authors certify that they have obtained all appropriate patient consent.

Financial support and sponsorship

Nil.

Conflicts of interest

There are no conflicts of interest.

Use of artificial intelligence (AI)-assisted technology for manuscript preparation

The authors confirm that there was no use of artificial intelligence (AI)-assisted technology for assisting in the writing or editing of the manuscript and no images were manipulated using AI.

REFERENCES

- 1. Yilmazkaya B, Circi R, Circi UP, Gurkahraman S, Yukselen MA, Yondem OZ, *et al.* Surgical Approaches in Left Anterior Descending Artery In-stent Stenosis. Ann thorac surg 2008;85:1586-90.
- 2. Fukui T, Takanashi S, Hosoda Y. Coronary Endarterectomy and Stent Removal in Patients with In-stent Restensis. Ann Thorac Surg 2005;79:558-63.
- 3. Shapira OM, Akopian G, Hussain A, Adelstein M, Lazar HL, Aldea GS, *et al.* Improved Clinical Outcomes in Patients Undergoing Coronary Artery Bypass Grafting with Coronary Endarterectomy. Ann Thorac Surg 1999;68: 2273-8.
- 4. Marinelli G, Chiappini B, Di Eusanio M, Di Bartolomeo R, Caldarera I, Marrozzini C, *et al.* Bypass Grafting with Coronary

Endarterectomy: Immediate and Long-term Results. J Thorac Cardiovasc Surg 2002;124:553-60.

- Soliman R, Ohri S, Hagag M, Rasekh F. Early and Midterm Results of Stent Endarterectomy for Left Anterior Descending Coronary Artery "Full Metal Jacket". Heart Surg Forum 2021;24:E467-73.
- Husain SS, Ahmed CM, Adhikary AB, Sunny SA, Hasan MN. Coronary Artery Bypass Graft with Endarterectomy and Stent Removal in Patient with Multivessel in Stent Restenosis. Mymensingh Med J 2017;26:680-3.
- Demir T, Egrenoglu MU, Tanrikulu N, Cizgici AY, Yildirim KI, Dindar I, *et al.* Surgical Revascularization of the Left Anterior Descending Artery with Multiple Failed Overlapping Stents. J Card Surg 2015;30:877-80.
- Bansal N, Magoon R, Dey S, ItiShri I, Walian A, Kohli JK, Kashav RC. Preoperative Combined Adiposity–Nutritional Index Predicts Major Adverse Cardiac and Cerebral Events following Off-pump coRonary Artery Revascularization (PANDORA): A Retrospective Single-Center Study. J Card Crit Care TSS 2022;5;214-21.
- 9. Nanda C, Mehta Y. Isolated Headache as a Symptom of the Acute Coronary Syndrome in a Case following Myocardial Revascularization. J Card Crit Care TSS 2022;6;89-90.

How to cite this article: Bharath V, Hote M. Coronary Revascularization following Failed Multiple Percutaneous Coronary Intravascular Stents. J Card Crit Care TSS. 2024;8:223-5. doi: 10.25259/JCCC_35_2024